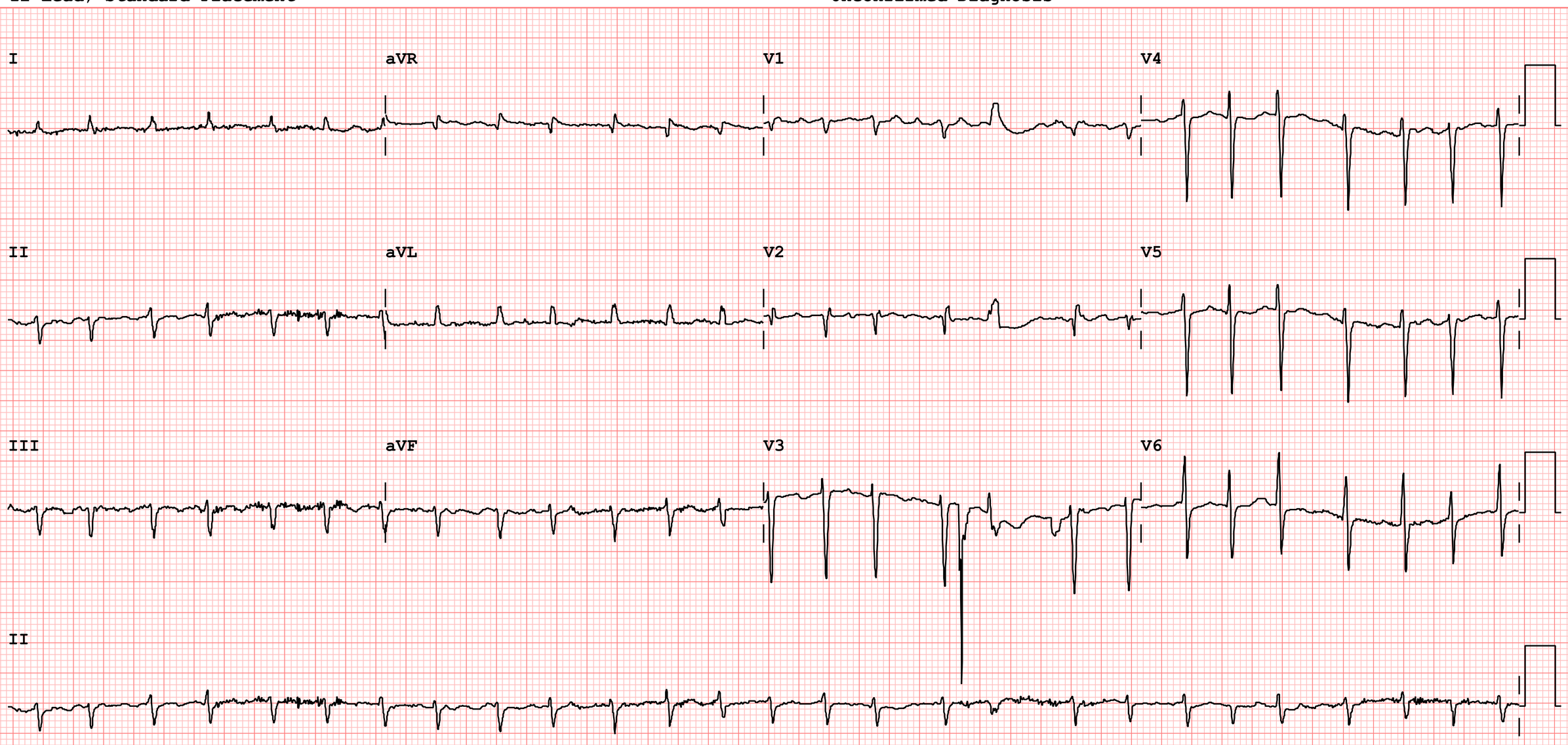
KONDE LAKSHMI 29/12/2022 13:48:47

72 Years Female SRINIVASA HEART CENTRE,HNK,WGL.

Rate	160	. ATRIAL FIBRILLATION WITH RAPID V-RATE.....A-rate 402
RR	375	. LEFT ANTERIOR FASCICULAR BLOCK.....axis(240,-40), init forces inf
PR		. BORDERLINE LOW VOLTAGE, EXTREMITY LEADS.....all extremity leads <0.6mV
QRSD	69	. ABNORMAL R-WAVE PROGRESSION, LATE TRANSITION.....QRS area<0 in V5/V6
QT	288	. BORDERLINE T ABNORMALITIES, INFERIOR LEADS.....T flat/neg, II III aVF
QTcB	470	
QTcF	399	
--AXIS--		
P		
QRS	-64	
T		

- ABNORMAL ECG -

12 Lead; Standard Placement Unconfirmed Diagnosis



Device: Speed: 25 mm/sec Limb: 10 mm/mV Chest: 10.0 mm/mV F 60~ 0.15-150 Hz 100B CL P?